Provided for non-commercial research and education use.
Not for reproduction, distribution or commercial use.



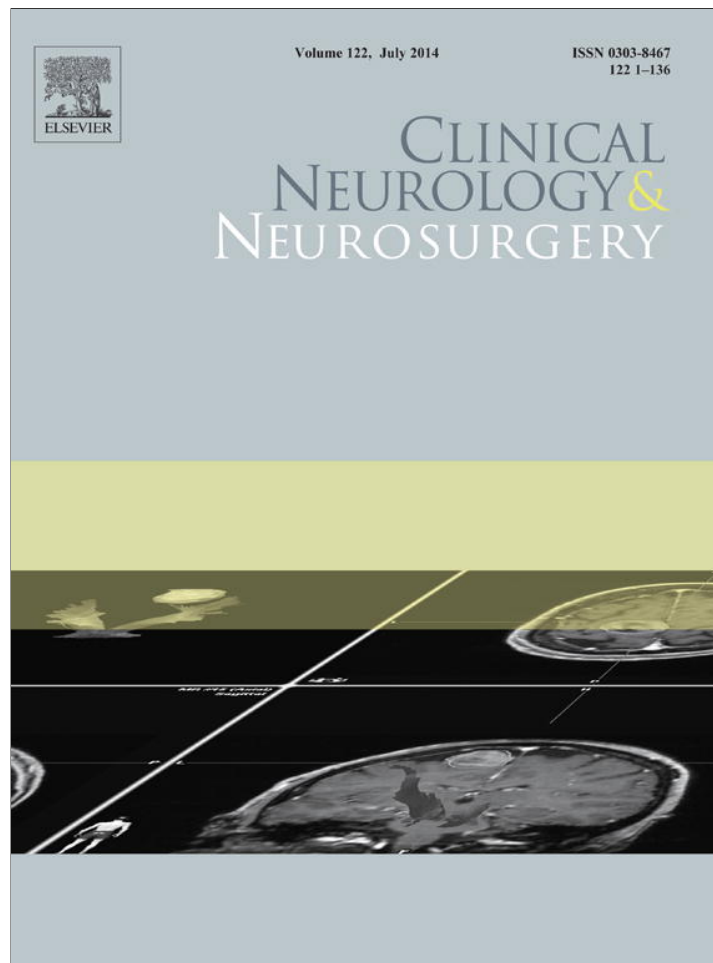

This article appeared in a journal published by Elsevier. The attached copy is furnished to the author for internal non-commercial research and education use, including for instruction at the authors institution and sharing with colleagues.

Other uses, including reproduction and distribution, or selling or licensing copies, or posting to personal, institutional or third party websites are prohibited.

In most cases authors are permitted to post their version of the article (e.g. in Word or Tex form) to their personal website or institutional repository. Authors requiring further information regarding Elsevier's archiving and manuscript policies are encouraged to visit:

<http://www.elsevier.com/authorsrights>

- [2] Hashimoto S, Kawamura J, Yamamoto T, Kinoshita A, Segawa Y, Harada Y, et al. Transient myoclonic state with asterixis in elderly patients: a new syndrome. *J Neurol Sci* 1992;109:132–9.
- [3] Hitomi T, Ikeda A, Inouchi M, Imamura H, Nakagawa T, Fumuro T, et al. Transient myoclonic state with asterixis: primary motor cortex hyperexcitability is correlated with myoclonus. *Intern Med* 2011;50:2303–9.

Nitin K. Sethi *

Department of Neurology, New York-Presbyterian Hospital, Weill Cornell Medical Center, New York, USA

* Correspondence to: Comprehensive Epilepsy Center, New York-Presbyterian Hospital, Weill Cornell Medical Center, 525 East, 68th Street, New York, NY 10065, USA. Tel.: +1 212 746 2346; fax: +1 212 746 8845.

E-mail address: sethinitinmd@hotmail.com

13 January 2014

Available online 15 April 2014

<http://dx.doi.org/10.1016/j.clineuro.2014.03.026>

Isolated photophobia as a presenting symptom of spontaneous subarachnoid hemorrhage



Keywords:

Photophobia
Subarachnoid hemorrhage
Symptom

Dear Editor,

A 59-year-old man with hypertension was admitted to the emergency department with a sudden onset of severe photophobia, 30 min prior to admission. There was no accompanying headache, vomiting, nausea, loss of consciousness, or seizure.

On physical examination, the only positive finding was moderate to severe photophobia. His neurological and fundoscopic examinations were completely normal. Computed tomography (CT) of the head revealed intraventricular hemorrhage in the third ventricle with mild extension to the perimesencephalic cistern (Fig. 1). Digital subtraction angiography (DSA) failed to reveal an aneurysm or arteriovenous malformation. Also, magnetic resonance imaging revealed no mass lesion and confirmed the CT findings (Fig. 2). As the initial diagnosis was nonaneurysmal, non-traumatic SAH, the patient was admitted to the neurosurgical intensive care unit. The follow-up period was uneventful and the patient was discharged home in stable condition eight days after the event. A repeat control DSA was performed one month later, without evidence of aneurysm or arteriovenous malformation.

The most characteristic initial symptom of SAH is the sudden onset of severe headache, frequently described as “the worst headache of my life”. Meningism, photophobia, nausea, vomiting, seizure, neck stiffness, and focal neurological deficits are all associated symptoms of SAH [1,2]. Isolated photophobia as a presenting symptom of SAH had never been reported.

Photophobia associated with SAH may be caused by vitreous hemorrhage, known as Terson syndrome, which has been reported in up to 15% of patients with SAH [3]. Fundoscopic examination can confirm the diagnosis as early as one hour after SAH. In our presented case, fundoscopic examination was normal, so the diagnosis of Terson syndrome was excluded. In this case, the mechanism of the photophobia was considered to be due to the involvement of the rostral midbrain in the vicinity of the Sylvian aqueduct of the

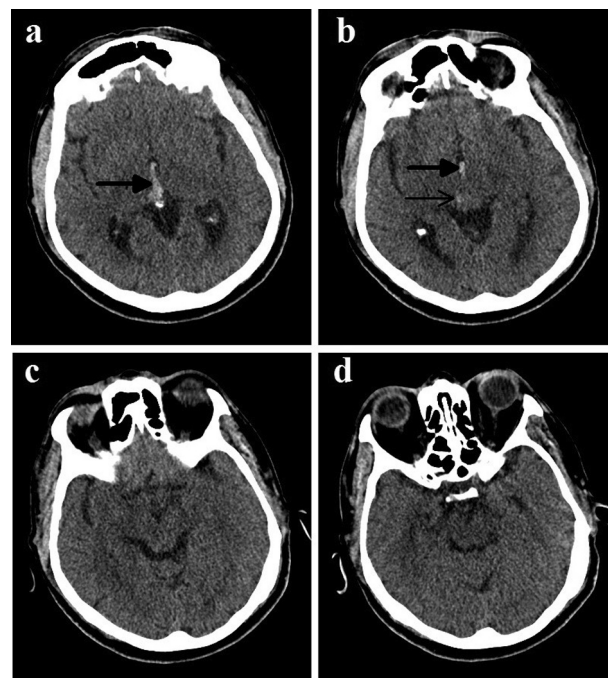

Fig. 1. Computed tomography of the head revealing intraventricular hemorrhage in the third ventricle (thick arrow), extending mildly to the perimesencephalic cistern (thin arrow).

third ventricle. A lesion in this area would involve efferent pupillary fibers on the dorsal aspect of the Edinger–Westphal nucleus, which is associated with the response to light.

Although the classic symptoms of the SAH are highly suggestive of the diagnosis, SAH may present with atypical signs and symptoms. Isolated symptoms without a headache may cause further misdiagnosis. An increased index of suspicion is mandatory to diagnose SAH, whereas a delayed diagnosis is known to result in a poor outcome [1,2].

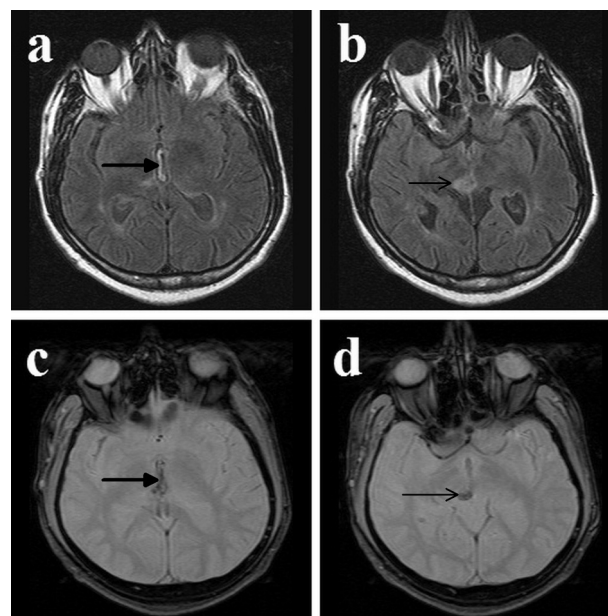

Fig. 2. Magnetic resonance imaging of the brain revealing intraventricular hemorrhage in the third ventricle (a, c), extending mildly to the perimesencephalic cistern (b, d).

Although SAH classically presents with the acute onset of a severe headache, the possibility of an atypical presentation, such as isolated photophobia, should be considered. Furthermore, SAH must be added to the differential diagnosis of isolated photophobia.

References

- [1] van Gijn J, Rinkel GJ. Subarachnoid haemorrhage: diagnosis, causes and management. *Brain* 2001;124:249–78.
- [2] Committee for Guidelines for Management of Aneurysmal Subarachnoid Hemorrhage, Japanese Society on Surgery for Cerebral Stroke. Evidence-based guidelines for the management of aneurysmal subarachnoid hemorrhage. *Neurol Med Chir* 2012;52:355–429.
- [3] Middleton K, Esselman P, Lim PC. Terson syndrome: an underrecognized cause of reversible vision loss in patients with subarachnoid hemorrhage. *Am J Phys Med Rehabil* 2012;91:271–4.

Umut Yücel Çavuş
*Department of Emergency Medicine, Dişkapi Yıldırım
Beyazit Training and Research Hospital, Ankara,
Turkey*

Sema Avcı
*Department of Emergency Medicine, Dişkapi Yilirim
Beyazit Training and Research Hospital, Ankara,
Turkey*

Ertan Sönmez
*Department of Emergency Medicine, Bezmialem
Vakif Gureba University, Faculty of Medicine,
Istanbul, Turkey*

Mehmet Sait Doğan
*Department of Radiology, Mardin State Hospital,
Mardin, Turkey*

Bora Gürer*
*Department of Neurosurgery, Ministry of Health,
Fatih Sultan Mehmet Education and Research
Hospital, Istanbul, Turkey*

* Corresponding author. Tel.: +90 506 316 42 01;
fax: +90 216 578 30 00.
E-mail address: boragurer@gmail.com (B. Gürer)

29 December 2013

8 March 2014

9 April 2014

Available online 6 May 2014

<http://dx.doi.org/10.1016/j.clineuro.2014.04.027>